Pig Spa Day

2024 MVMA WINTER MEETING ROBERT J CALLAN, DVM, MS, PHD, DACVIM RETIRED PROFESSOR EMERITUS COLORADO STATE UNIVERSITY RCALLAN@COLOSTATE.EDU



What is a Pig Spa Day?

Once or Twice a year

- Body Weight and Body Condition Score
- Health Exam
- Bloodwork
- Skin Evaluation
- Ear Exam and Cleaning
- Eye Exam and Cleaning Hoof Trim
- Dental Exam
- Vaccinations
- Review Medications

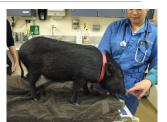

1

2

Initial Exam Held off feed and water the night before **Body Weight Body Condition Score** More like a torpedo Less like a hippo Basic Physical Exam Auscultation Others to follow

Restraint – Less is More

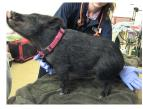



3

Pot Bellied Pig Sedation and Anesthesia

Maropitant: 1 mg/kg SQ or IM Midazolam: 0.2-0.3 mg/kg

IM vs Intranasal

Butorphanol: 0.2-0.3 mg/kg IM Isoflurane Mask

• Induce @ 5% to effect (5 minutes)

• Maintain @ 2-3%

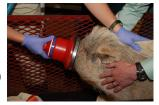

Maintaining Anesthesia



5 6

Domestic Pig Sedation and Anesthesia

Pot Bellied Pig Protocol?

Telazol/Ketamine/Xylazine

- Reconstitute 500 mg vial of Telazol with
- · 2.5 ml 100 mg/ml Xylazine
- 2.5 ml 100 mg/ml Ketamine
- Administer at 1 ml/50-70 lb BW IM
- Maintain with isoflurane as needed

Supplemental O₂ is always good

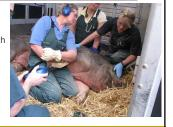

Blood Collection OR WITH ULTRASOUND HELP

7

Skin Evaluation

Skin Evaluation

CRY, CRUSTY, SCALY SKIN

Common Nutrition

8

VegetablesVitamin A

• Vitamin E

Bathe with Karyolitic Shampoo

Moisturizer Sunscreen

PRASITES

Mites - Scabies

Owner may note that they itch as well

Lice

- 300 ug/kg SQ in neck
- Repeat for a total of 3 times every 2 weeks

9 10

External Parasites

SARCOPTES

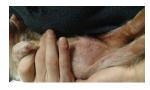

LICE



Cutaneous Squamous Cell Carcinoma

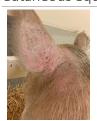

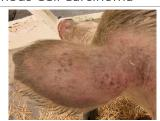

11 12

Ear Exam

Regular Cleaning

Any veterinary ear cleaner

Cotton Balls

Cotton Swabs

Did you Know?

Idiopathic deafness can occur following general anesthesia in swine. Typically resolves in 1-3 weeks

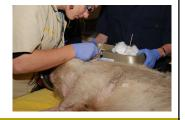

Ear Exam

13 14



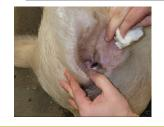

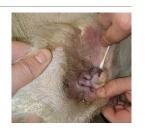

Eye Exam Clean dirt and debris around eyes. Check for entropion

15 16

Entropion

Congenital
• Less common

Acquired

- Obesity is most common cause
- Often difficult to control
- Try to lose weight first Surgical corretion



Piggy Sue

6/14/2019 PRE-SURGERY



7/19/2019



17 18



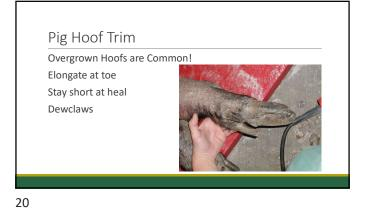





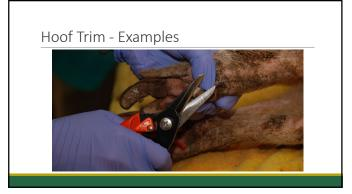



Hoof Trim

Start at the tip of the toe

Trim back to line parallel with Lamina and flat with the heel Use bright flashlight

Trim dorsal hoof wall working at the tip to get a straight dorsal hoof wall line.



Hoof Trim

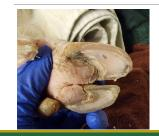

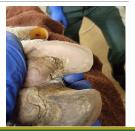

25 26

Dental Issues

Gingivitis Dental Tartar Tusk Length **Tooth Abscess**

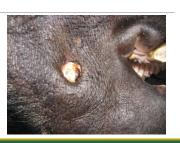

Dental Issues - Tusks

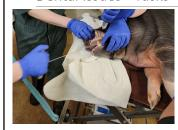

Tusk Trim

- Gigli or Obstetrical Wire Trim to a length above the gingiva that is approximately equal to the width at the base of the tooth.
- Syringe with water to help keep tooth cool and not damage the
- root. Dremel to round off edges

27 28

Vaccinations

Optional, most pet pigs are isolated from other pigs.
• Except if they are boarded

- Shelters and rescues

Environmental and Zoonotic Pathogens

- Erysipelas
- Leptospirosis
- Rabies (none labeled for swine)
- Tetanus (or CD-T)

Pre-partum Sow, add E. coli and Rotavirus

Medications

Some long term conditions

Chronic Arthritis

- Meloxicam 0.5 mg/kg PO q24h
- Gabapentin 5-7 mg/kg PO q12h

Behavioral Issues

• Fluoxetine (Prozac) 1-2 mg/kg PO q24h



29 30

